New Journal of Physics

The open access journal for physics

Non-invasive characterization of intracranial tumors by magnetic resonance elastography

M Simon^{1,8}, J Guo^{2,8}, S Papazoglou^{2,3}, H Scholand-Engler¹, C Erdmann¹, U Melchert¹, M Bonsanto⁴, J Braun⁵, D Petersen¹, I Sack^{2,7} and J Wuerfel^{1,3,6,7}

¹ Institute of Neuroradiology, University Luebeck, Ratzeburger Allee 140, D-23568 Lübeck, Germany
² Department of Radiology, Charité University Medicine Berlin, Charitéplatz 1, D-10117 Berlin, Germany
³ NeuroCure Clinical Research Center, Charité University Medicine Berlin, Charitéplatz 1, D-10117 Berlin, Germany
⁴ Department of Neurosurgery, University Medical Center Schleswig-Holstein, Campus Lübeck, Ratzeburger Allee 140, D-23568 Lübeck, Germany
⁵ Institute of Medical Informatics, Charité University Medicine Berlin, Charitéplatz 1, D-10117 Berlin, Germany
⁶ Institute of Neuroradiology, University Medical Center Göttingen, Robert-Koch-Str. 40, D-37075 Göttingen, Germany
E-mail: ingolf.sack@charite.de and jens.wuerfel@charite.de

New Journal of Physics **15** (2013) 085024 (14pp) Received 14 January 2013 Published 22 August 2013 Online at http://www.njp.org/ doi:10.1088/1367-2630/15/8/085024

Abstract. Presurgical, non-invasive methods of differentiating brain tumors have remained unsatisfactory even for specialized academic hospitals. Despite major advances in clinical and neuroradiological diagnostic techniques, the majority of neurooncology patients still need to undergo a brain biopsy for diagnosis. Recent single cell experiments suggested that biomechanical cell properties might be very sensitive in detecting cellular malignancy. Accordingly, we investigated magnetic resonance elastography (MRE) as an investigative tool for the clinical routine diagnostic work-up of intracranial neoplasm. In order

⁷ Authors to whom any correspondence should be addressed.

⁸ Both authors contributed equally.

Content from this work may be used under the terms of the Creative Commons Attribution 3.0 licence. Any further distribution of this work must maintain attribution to the author(s) and the title of the work, journal citation and DOI. to obtain sufficient spatial resolution for the biomechanical characterization of intracranial tumors, we modified a recently introduced least-squares solution of the stationary wave equation, facilitating stable solutions of the magnitude $|G^*|$ and the phase angle φ of the complex shear modulus G^* . MRE was added to a routine diagnostic or presurgical neuroradiological magnetic resonance imaging work-up in 16 prospective patients and it was well tolerated in all cases. Our preliminary tumor MRE data revealed alterations in viscoelastic constants, e.g. a loss of stiffness in malignancies compared to healthy reference tissue, or benign variants. Based on larger studies on selected tumor entities to establish threshold and reference values for future diagnostic purposes, MRE may thus provide a predictive marker for tumor malignancy and thereby contribute to an early noninvasive clinical assessment of suspicious cerebral lesions.

Contents

1.	Introduction									
2.	2. Background: from magnetic resonance imaging to viscoelasticity parameters									
	2.1. V	Wave field acquisition	3							
	2.2. E	Elastic waves	4							
	2.3. V	Viscoelasticity	4							
	2.4. F	Reconstruction of $ G^* $ and ϕ	5							
3.	Material and methods									
	3.1. 5	Subjects	5							
		Magnetic resonance elastography	6							
	3.3. F	Post-processing and image analysis	6							
4.	Result	S	7							
5.	Discus	ssion	11							
Ac	knowle	edgments	13							
Re	ference	es	13							

1. Introduction

In daily clinical routines, the physical examination of a patient, including manual palpation, provides a traditional—and even today a most important—key to medical diagnosis. While palpation is a routine technique for the examination of soft tissue, e.g. searching for breast or abdominal pathology (Greenleaf *et al* 2003), it is hardly practical for investigating the brain that is protected from palpation by the skull. Physical examination of the brain has thus fallen exclusively to pathologists and neurosurgeons. However, the recent development of cerebral magnetic resonance elastography (MRE) (Muthupillai *et al* 1995) may bring the clinical diagnoses of central nervous system diseases into the purview of physicists. Gentle shear vibrations of the brain combined with motion-sensitive magnetic resonance imaging (MRI) provide a probe for intracranial viscoelasticity measurements (Green *et al* 2008, Kruse *et al* 2008, Sack *et al* 2008, Pattison *et al* 2010, Bayly *et al* 2012). This principle was recently proven sensitive to the maturation of the brain (Sack *et al* 2009, Sack *et al* 2011) as well as to the disseminated disruption of brain parenchymal tissue integrity related to Alzheimer's

disease (Murphy et al 2011), multiple sclerosis (Wuerfel et al 2010, Streitberger et al 2012) and hydrocephalus (Streitberger et al 2011, Freimann et al 2012). In murine models, MRE revealed a decrease in the brain's shear modulus due to demyelination, extracellular matrix degeneration (Schregel et al 2012) and inflammation (Riek et al 2012). A preliminary study reported on the non-invasive assessment of brain-tumor consistency by MRE compared to an intraoperative assessment, but it failed to provide a quantitative metric of viscoelasticity (Xu et al 2007). In general, there is a paucity of data related to focal lesions. MRE still suffers from limited spatial resolution due to ill-posed inverse problems required for parameter recovery (Manduca et al 2001). We thus modified a recently introduced least-squares solution of the stationary wave equation (Papazoglou et al 2012) in order to facilitate stable solutions of the magnitude $|G^*|$ and the phase angle φ of the complex shear modulus G^* . In this pilot study we used the improved capability of MRE to obtain spatially resolved maps of viscoelastic constants for the biomechanical characterization of cerebral tumors in their natural environment. If successful, MRE may provide a predictive marker for tumor malignancy and thus contribute to an early non-invasive clinical assessment of suspicious cerebral lesions. Our motivation to investigate intracranial malignancies by cerebral MRE is based on current reports on the sensitivity of biomechanical parameters in tumor cells. Here, the mechanical interaction between tissue matrix and tumor cells was shown to be highly influential to tumor progression, migration and metastatic transformation (Suresh 2007, Fritsch et al 2010, Katira et al 2012). Given the scaling properties of multi-hierarchic viscoelastic networks in biological tissue, MRE is potentially capable of scaling such-transient and permanent-biomechanical qualities of tumor cells into the image contrast of in vivo MRI (Posnansky et al 2012).

2. Background: from magnetic resonance imaging to viscoelasticity parameters

In this section we will briefly review the acquisition of motion fields by MRE and outline the reconstruction algorithm used in this study.

2.1. Wave field acquisition

Motion sensitivity in MRE is acquired in the phase of the complex MRI signal (Muthupillai *et al* 1995). When a magnetic field gradient g_j is exposed to signal-emitting particles which move with the trajectory u_j , their spin phase φ_j accumulates over time τ (Bernstein *et al* 2004)

$$\varphi_j(\mathbf{r}) = \gamma \int_0^\tau g_j(t) u_j(\mathbf{r}, t) \,\mathrm{d}t,\tag{1}$$

r is the position vector and γ denotes the gyromagnetic ratio. Since γ is high for protons $(267/2\pi \text{ MHz T}^{-1})$, MRI possesses inherent high motion sensitivity. The index $j \in \{x_1 = x, x_2 = y, x_3 = z\}$ refers to the coordinate axes of the MRI scanner, which are given by the direction of the motion encoding gradient g_j . Thus, tracking phases in three orthogonal directions allows the three components of the displacement field to be obtained.

The motion field components u_j can be obtained from the spin phase φ_j by solving equation (1) numerically or by analytical expressions, as can be readily derived if both u_j and

IOP Institute of Physics **O**DEUTSCHE PHYSIKALISCHE GESELLSCHAFT

 g_i oscillate with harmonic functions (Hirsch *et al* 2012)

$$u_j(\mathbf{r}) = \xi \phi_j(\mathbf{r}), \quad \text{with } \xi = \frac{\pi (\tau^2 f^2 - 1)}{\gamma g_j^0 \tau \, \sin(\pi N \tau f)},\tag{2}$$

 g_j^0 is the amplitude of the gradient in the x_j -direction, N denotes the number of sinusoidal gradient cycles and f is the applied vibration frequency.

2.2. Elastic waves

The measured wave field $\mathbf{u} = \mathbf{u}_l + \mathbf{u}_t$ comprises of longitudinal (compression) waves \mathbf{u}_l and transverse (shear) waves \mathbf{u}_t . The Helmholtz decomposition of \mathbf{u} yields the curl-field \mathbf{c} , which is free of compression terms, i.e.

$$\mathbf{c} = \nabla \times \mathbf{u} = \nabla \times \mathbf{u}_t \,, \tag{3}$$

which we will consider further for the recovery of the shear modulus (Landau and Lifschitz 1986). A practical way of calculating derivative-components $\partial u_j / \partial x_k$ from raw-phase data was proposed in (Papazoglou *et al* 2009)

$$\frac{\partial u_j}{\partial x_k} = \xi - \mathbf{i} \cdot \exp\left(-\mathbf{i}\phi_j\right) \cdot \frac{\partial}{\partial x_k} \exp\left(\mathbf{i}\phi_j\right),\tag{4}$$

where ξ refers to the factor in equation (2). φ_j is wrapped ($\varphi_j \in [0, 2\pi)$), while its derivative is wrap-free and unbiased, as the phase difference of two adjacent voxels does not exceed π . The curl components $c_i(t)$ are calculated from $\partial u_j/\partial x_k$, followed by a Fourier transformation, resulting in complex components $c_j^*(f)$ (please note: the time dependence of $c_i(t)$ arises from repeated scans with an increasing phase shift between u_j and g_j , allowing us to capture the time–space propagation of the waves). Applying the Helmholtz decomposition and correspondence principle (Carcione 2007), the rotational field $\mathbf{c}^*(f)$ is governed by the ordinary three-dimensional (3D) time-harmonic wave equation:

$$-\rho\omega^2 \mathbf{c}^* = G^* \Delta \mathbf{c}^*. \tag{5}$$

This involves the complex-valued shear modulus G^* , the material's density ρ and the angular drive frequency ω . Δ denotes the 3D-Laplacian.

2.3. Viscoelasticity

The purpose of MRE is to solve equation (5) for the complex shear modulus G^* , which can be represented by the sum of storage and loss modulus, i.e. $G^* = G' + iG''$, or by its magnitude and phase angle

$$G^* = |G^*| \left(\cos\varphi + i\sin\varphi\right). \tag{6}$$

The magnitude of the complex shear modulus $|G^*|$ quantifies the amount of storage and loss properties—both are expected to rise when the network density in biological tissue increases (Posnansky *et al* 2012). The phase angle $\phi = \arctan(G''/G') \in [0, \pi/2]$ is linked to the geometry of the viscoelastic lattice by the so-called springpot model, which predicts a frequency powerlaw in G^* with the powerlaw exponent α (also referred to as the 'loss tangent') (Schiessel and Blumen 1995)

$$G^* \sim (i\omega)^{\alpha}$$
, with $\alpha = \frac{2}{\pi} \varphi \in [0, 1]$. (7)

New Journal of Physics 15 (2013) 085024 (http://www.njp.org/)

2.4. Reconstruction of $|G^*|$ and ϕ

Equation (5) can be rewritten in terms of $|G^*|$ and ϕ following the notation of (Papazoglou *et al* 2012):

$$|G^*| \begin{bmatrix} \cos\varphi & -\sin\varphi \\ \sin\varphi & \cos\varphi \end{bmatrix} \Delta \mathbf{x}_j = -\rho\omega^2 \mathbf{x}_j, \quad \text{with } \mathbf{x}_j = \begin{bmatrix} \operatorname{Re}(c_j^*) \\ \operatorname{Im}(c_j^*) \end{bmatrix}.$$
(8)

As can be seen, the Laplace operator causes a scaled rotation of vector \mathbf{x}_j with angle ϕ . Thus, the scalar-product of $\Delta \mathbf{x}_j$ and \mathbf{x}_j ,

$$\Delta \mathbf{x}_j \cdot \mathbf{x}_j = -\left|\Delta \mathbf{x}_j\right| \left|\mathbf{x}_j\right| \cos\varphi,\tag{9}$$

can be solved for ϕ in a least-squares sense:

$$\varphi = \arccos\left(-\frac{\sum_{j=1}^{3} \left[\Delta \operatorname{Re}(c_{j}^{*})\operatorname{Re}(c_{j}^{*}) + \Delta \operatorname{Im}(c_{j}^{*})\operatorname{Im}(c_{j}^{*})\right] \left|\Delta c_{j}^{*}\right| \left|c_{j}^{*}\right|}{\sum_{j=1}^{3} \left(\left|\Delta c_{j}^{*}\right| \left|c_{j}^{*}\right|\right)^{2}}\right).$$
 (10)

For the recovery of $|G^*|$, we consider the magnitude of equation (5), i.e. $\rho \omega^2 |c_j^*| = |G^*|\Delta c_j^*|$, which is solved accordingly:

$$|G^*| = \rho \omega^2 \frac{\sum_{j=1}^3 |\Delta c_j^*| |c_j^*|}{\sum_{j=1}^3 |\Delta c_j^*|^2}.$$
(11)

3. Material and methods

3.1. Subjects

We prospectively enrolled 16 patients (age range 26–78 years, mean 55.1 years, 11 female) with suspected intracranial malignancies, who were sent for initial diagnosis or preoperative planning to the Institute of Neuroradiology, University Lübeck, Germany. Inclusion criteria, initial physical examination and patient history were obtained by a senior neurosurgeon [MB] in consensus with a neurologist and a radiologist familiar with the MRE procedure [JW]. MRE acquisition supplemented an elaborated neuroradiological MRI brain tumor protocol, including T1-weighted (T1w) imaging pre- and post-single dose gadobutrol enhancement, T2-weighted (T2w) and T2*-weighted imaging, diffusion-weighted imaging, fluid attenuated inversion recovery (FLAIR) and susceptibility-weighted imaging. Patients presenting a tumor hemorrhage, enlarged tumor-related blood vessels or vascular abnormalities such as aneurysms or cavernoma were excluded from the study. The MRI reading was performed in collaboration with three experienced radiologists [JW, MS, DP].

The study was approved by the local ethics committee and was conducted in accordance with the Declaration of Helsinki in its currently applicable version, the guidelines of the International Conference on Harmonisation of Good Clinical Practice and with current German laws. All participants gave informed written consent prior to study onset.

3.2. Magnetic resonance elastography

Every participant underwent a 3D MRE examination at 45 Hz excitation frequency. We chose a 3D MRE protocol as it allowed us to decompose the wave field according to equation (3) for suppressing rigid transformations and compression wave artifacts. Furthermore, we considered the volume coverage of 3D MRE important for selecting the most appropriate image slice through the tumor masses. However, these benefits were at the cost of a higher time requirement, as compared to two-dimensional (2D) MRE which prevented multifrequency MRE as proposed in (Papazoglou *et al* 2012).

All experiments were run additional to the routine neuroradiological work-up in a 3 Tesla clinical routine MRI scanner applying an eight channel head coil (Achieva 3T, Philips[®] Hamburg, Germany). The harmonic vibrations were introduced by a head-cradle driver that was mounted on a loudspeaker membrane by a rigid piston. The main vibration direction was parallel to the principal axis of the magnet (figure 1(a)). The MRE imaging protocol comprised multi-shot echo planar imaging with a sinusoidal motion-encoding gradient g_j of $\tau = 20$ ms, N = 1 periods (equivalent to 50 Hz gradient frequency according to fractional motion encoding (Rump *et al* 2007)) and an amplitude $g_j^0 = 35$ mT m⁻¹, that was subsequently toggled along all three Cartesian axes x_j of the scanner system. Twelve image slices (slice thickness 3 mm, inplane resolution 3×3 mm², no gap) were acquired for each motion component. The dynamics of the shear wave field in each image slice was acquired by eight instances over a full vibration period by increasing the delay between the onset of the vibration and the start of motion encoding. Further imaging parameters were: repetition time (TR) = 1067 ms, time to echo (TE) = 50 ms, field of view (FoV) = $241 \times 217 \times 36$ mm³, matrix size = $72 \times 80 \times 12$ and total measure time = 140 s. The central slab was positioned within the tumor center.

3.3. Post-processing and image analysis

Post-processing steps preceding inversion are illustrated in figure 1(b) for a central image slice from patient 1. From the raw phase data φ_j , the complex curl components c_j^* were derived with the aid of equation (4) and as further outlined above. Numerical derivatives were calculated, employing 3D-gradient schemes within the symmetric two-pixel neighborhood as proposed in (Anderssen and Hegland 1999). No further filter was applied for the inversions given by equations (10) and (11).

For each patient, tumor viscoelasticity was analyzed by means of $|G^*|$ - and ϕ -maps. For this, a region-of-interest (ROI) was created delineating the central tumor volume defined in consensus reading by three experienced raters (J.G., and two neuroradiologists, M.S. and J.W.) on T2w and corresponding T2*w magnitude images. Native T1w, contrast enhanced T1w and FLAIR images were used for further comparison. Although some brain tumor entities show a strong contrast enhancement and/or a blood brain barrier breakdown, others do not take up contrast at all. Furthermore, the region highlighted by contrast enhancement often does not reflect the infiltration zones of tumor cells. Thus, tumor borders are often more reliably depicted by focal alterations in T2w images, although differentiation from perifocal edema on conventional MRI often remains challenging. An individual reference ROI was selected in the corresponding area of the contralateral hemisphere within normal appearing white matter (NAWM). $|G^*|$ - and ϕ -values were averaged within these ROI and used for calculating the parameter ratios between the tumor and contralateral reference region in order to minimize age and gender effects (Sack *et al* 2009).

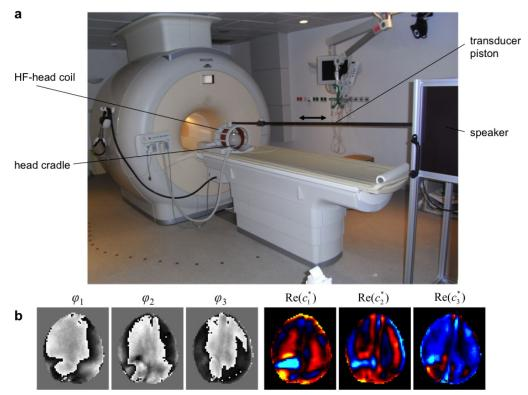

IOP Institute of Physics **D**EUTSCHE PHYSIKALISCHE GESELLSCHAFT

Figure 1. Technical setting of cerebral MRE for acoustic stimulation and wavefield post processing, (a) driver setup comprising of an acoustic speaker, the membrane of which was connected by an extended carbon-fiber piston to a head cradle inside the head coil of the MRI scanner. (b) Pre-inversion post-processing included the unfolding of wrapped phase data φ_j according to equation (4), yielding spatial derivatives used for calculating the complex-valued components of the curl field \mathbf{c}^* .

4. Results

The detailed histological work-up showed primary brain parenchymal tumors of various differentiation stages and the World Health Organization (WHO) gradings: oligodendroglioma WHO II (n = 2), multiform glioblastoma WHO IV (n = 3), malignant glioma WHO II (n = 1), astrocytoma WHO II (n = 1), oligoastrocytoma WHO II (n = 1), anaplastic astrocytoma WHO III (n = 1), anaplastic oligoastrocytoma WHO III (n = 1) as well as benign (n = 1) and a malignant meningeoma (n = 1). Furthermore, we found primary cerebral lymphoma (n = 1), and three solitary cerebral metastases of bronchial low-grade adeno carcinoma (n = 1). Nine of the tumors were located in the left hemisphere, seven in the right one. A detailed overview is presented in table 1.

Representative morphological details and anatomical locations are demonstrated by T2w and contrast-enhanced T1w images, comprising an oligastrocytoma WHO III, a meningeoma WHO I and a glioblastoma WHO IV (figure 2). Viscoelastic tissue properties assessed separately for the tumor and a contralateral healthy white matter region including $|G^*|$, ϕ and their

Number	Sex	Age	Entity (histologically confirmed)	tumor size (mm ³)	localization	Hemisphere
1	F	74	Primary b cell lymphoma	$12 \times 12 \times 12$	basal ganglia	left
2	F	28	Oligodendroglioma WHO II	$50 \times 59 \times 41$	frontal	right
3	М	57	Multiform glioblastoma WHO IV	$74 \times 38 \times 46$	parietooccipital	left
4	М	55	Malignant glioma WHO III	$30 \times 21 \times 24$	temporal	left
5	F	32	Astrocytoma WHO II	$61 \times 69 \times 66$	hemisphere	right
6	F	78	Malignant anaplastic Meningeoma	$74 \times 31 \times 48$	occipital	right
7	F	56	Solitary metastasis of low-grade bronchial adenocarcinoma	14 × 12 × 11	parietal	right
8	Μ	26	Oligoastrocytoma WHO II	$65 \times 45 \times 40$	temporal	left
9	М	69	Multiform glioblastoma WHO IV	$19 \times 22 \times 17$	temporal	left
10	F	38	Anaplastic astrocytoma WHO III	$29 \times 29 \times 31$	frontal	left
11	F	57	Malignant glioma WHO III (anaplastic oligoastrocytoma)	$36 \times 24 \times 28$	frontal	left
12	F	74	Meningeoma	$46 \times 30 \times 20$	parietal	right
13	F	60	Oligodendroglioma WHO II	$50 \times 30 \times 35$	temporal	right
14	F	63	Metastasis of adenocarcimona (colon)	$23 \times 23 \times 23$	frontal	left
15	F	61	Metastasis of neuroendocrine carcinoma	$24 \times 24 \times 31$	central	right
16	Μ	53	Glioblastoma WHO IV	$26 \times 29 \times 30$	frontoparietal	left

Table 1. Patient data, histological classification, size and position of all tumors enclosed in this study.

IOP Institute of Physics **O**DEUTSCHE PHYSIKALISCHE GESELLSCHAFT

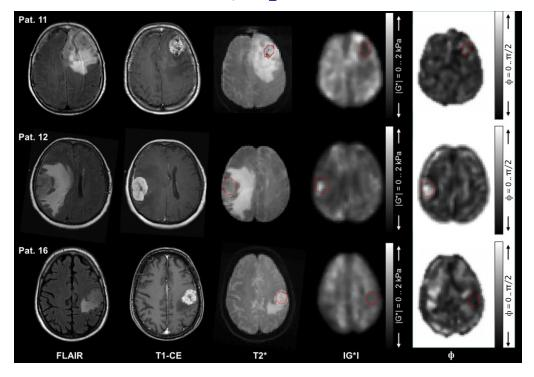

Figure 2. Anatomical scans and parameter maps of three cases with high similarity on conventional MRI: patient 11 presented with an anaplastic oligoastrocytoma (WHO III); patient 12 with a benign meningeoma (WHO I); and patient 16 with a high-grade glioblastoma (WHO IV). In contrast to the similarity on the anatomical conventional MRI, the biomechanical properties distinctly differentiate the tumor entities on the parameter maps, as already visible to the naked eye. ROI are demarcated as red dotted lines. (a) FLAIR; (b) T1-weighted MRI, (c) MRE magnitude image contrast (T2*-weighted), (d) $|G^*|$ -map according to equation (11), (e) ϕ recovered by equation (10).

normalized values are shown in table 2. The tumor $|G^*|$ values range from 0.893 to 2.131 kPa. The lowest value was observed in a glioblastoma WHO IV, the highest in a meningeoma WHO I. ϕ_{tumor} ranges from 0.207 to 0.749, with the lowest value observed in a metastasis of a bronchial adeno carcinoma, the highest value in a meningeoma. Normalization of $|G^*|_{\text{tumor}}$ and ϕ_{tumor} by reference values permits the comparison of all cases studied and the viscoelastic alteration in the tumors can be directly appreciated (figure 3).

Among the investigated intracranial tumors, one metastasis (pt. 14) and the lymphoma (pt. 1) showed $|G^*|$ -values comparable to healthy or NAWM (6.5% stiffer and 7.4% softer, respectively). As expected, both meningeomas (pt. 6 and 12) exceeded largely in $|G^*|$ values (30 and 39% stiffer than NAWM). All other tumors (n = 12) presented us with pronounced loss of $|G^*|$ (10–52% softer than NAWM). Regarding tumor entity and WHO classification, we found that those primary brain tumors of highest malignancy WHO IV presented with the highest loss of stiffness (33.6–52% softer than NAWM). Malignancies of WHO II and III (n = 7) were 10.9–42.3% softer, with the exception of an astrocytoma with a porous appearance already on conventional MRI (51.2% softer; pt. 5, WHO II). Metastases as secondary intracranial tumors

No.	$ G^* t \text{ kPa}^{-1}$	$ G^* $ wm kPa ⁻¹	Ratio $ G^* $ ($t \text{ wm}^{-1}$)	φt	ϕ wm	Ratio ϕ (t wm ⁻¹)
1	1.379	1.489	0.926	0.244	0.429	0.568
2	1.572	2.476	0.635	0.338	0.47	0.719
3	0.893	1.862	0.480	0.281	0.476	0.591
4	1.388	1.904	0.729	0.371	0.256	1.448
5	0.895	1.834	0.488	0.408	0.526	0.776
6	2.054	1.578	1.302	0.749	0.328	2.282
7	1.155	1.525	0.757	0.207	0.242	0.857
8	1.531	1.792	0.854	0.319	0.233	1.372
9	1.503	2.460	0.611	0.346	0.363	0.952
10	1.546	1.735	0.891	0.211	0.196	1.072
11	1.222	1.773	0.689	0.473	0.325	1.454
12	2.131	1.533	1.390	0.674	0.207	3.250
13	1.186	2.054	0.577	0.368	0.522	0.705
14	1.539	1.445	1.065	0.364	0.581	0.627
15	1.067	1.768	0.604	0.377	0.514	0.734
16	1.324	1.994	0.664	0.273	0.402	0.680

Table 2. $|G^*|$ -, ϕ - values in tumor and in reference tissue (NAWM) as well as the parameter ratios between both regions of all 16 patients.

 $|G^*|$ values are taken as the magnitude of the complex modulus; t =tumor; wm = white matter; ratio $|G^*|$ ($t \text{ wm}^{-1}$) = $|G^*|t/|G^*|$ wm; ratio ϕ (t/wm) = $\phi t/\phi$ wm.

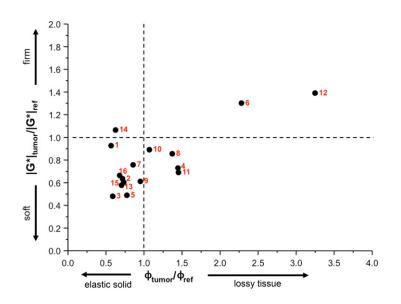

Figure 3. Viscoelastic characterization of cerebral tumors based on the ratios of $|G^*|$ and ϕ between tumor and healthy white matter tissue.

presented us with ratios $|G^*|$ between 0.604 and 1.065, in a wide range compared to white matter control values.

Tumor viscoelastic properties were also dependent on tissue composition, e.g. the development of cystic cavities or the degree of central tumor necrosis.

New Journal of Physics 15 (2013) 085024 (http://www.njp.org/)

5. Discussion

Intracranial tumors are the most common neoplasms in children and adolescents. In adults, 2% of all cancer deaths are caused by brain tumors (Kaye et al 1995). However, the presurgical diagnostic tools available for the neuroradiological work-up of intracranial neoplasms are limited and a diagnosis, as well as the visualization of tumor margins based on current non-invasive imaging techniques, has remained challenging and sometimes insufficient, even for specialized university hospitals. Therefore, the majority of patients still need to undergo an invasive biopsy in order to make and/or to confirm the diagnosis. A variety of brain tumor classifications have been suggested, mainly derived from the primary cell type of the original tumor (e.g. neuroectodermal, neuroglial, lymphoid). The tumor differentiation stage defines the histological appearance of the cells, varying from increased but normal appearing cellularity, increased number of mitotic cells and heightened vascularity, to marked cellular pleomorphism and necrosis. The cellular features also govern macroscopical characteristics of intracranial tumors-e.g. from diffusely invading, non-capsulated low-grade malignancies without obvious hypervascularity, that can hardly be distinguished from the surrounding brain parenchyma— to the fast-growing, highly vascularized glioblastoma with central necrosis. Tumors of different origins develop with diverging disease courses that range from benign tumors requiring no treatment to devastating brain tumors needing neurosurgical intervention, to inoperable neoplasms with poor prognoses and an extremely limited patient life expectancy of only a few months. Despite this wide variation in individual outcome, at the time of diagnosis differentiating between these tumor entities using conventional MRI techniques often remains difficult and sometimes impossible, requiring confirmation by invasive biopsy. Examples of look-alike tumor appearances that largely differ in origin and clinical impact are illustrated by routinely applied MRI sequences (figure 2). Although the presented set of tumors range from a benign meningeoma to a devastating multiform glioblastoma, an unambiguous differential diagnosis based on the routinely applied MRI was not possible. In the literature, only one preliminary case study has been published to date that addresses in situ elastic properties of intracranial tumors (Xu et al 2007). Xu et al performed MRE in four meningeoma, one schwanoma and one hemangiopericytoma, yielding a good agreement between the relative tumor elasticity results and the tumor consistency reported by the neurosurgeon.

In our exploratory prospective study, we supplemented an extensive neuroradiological work-up of suspected brain masses in 16 patients, using MRE to provide for the first time elasticity- and viscosity-related parameters $|G^*|$ and ϕ of brain tumors. While $|G^*|$ is a standard viscoelastic parameter that relates to the firmness of solid materials, we would like to further explain ϕ . Despite the relation between ϕ and the powerlaw exponent of the springpot model (see equation (7)), the reconstruction of ϕ according to equation (10) provides data numerically independent of any viscoelastic model. The springpot-requirement— identical loss tangents in both storage and loss modulus, $\partial \log G'/\partial \log(\omega) = \partial \log G''/\partial \log(\omega) = \text{const} = \alpha$ — provides a relationship between the phase angle ϕ and α . Of note, the relationship $\alpha = 2/\pi \cdot \phi$ is not a general property of hierarchical viscoelastic lattices but is, rather, specifically linked to fractalladder arrangements of viscoelastic network elements (Schiessel and Blumen 1995). In more general terms, soft tissue may obey scaling within a limited, so-called transitional state without uniform slopes in log *G*'and log *G''* (Jurjiu *et al* 2002). As a consequence, the predictability of α by ϕ is limited, and α -values based on ϕ may differ from the values determined by fitting $G^*(\omega)$ -dispersion functions in 2D multifrequency MRE (Sack *et al* 2009, Wuerfel *et al*

2010, Streitberger *et al* 2011, Streitberger *et al* 2012). Nonetheless, the ratio G''/G' is sensitive to the geometry of viscoelastic networks, as recently demonstrated by Guo *et al* (2012). In this study viscoelastic structure elements were added to agarose-based MRE phantoms, transforming initially elastic and non-viscous materials into lossy compounds with high network density. The density of network elements is not necessarily related to the number of crosslinks of the network, but rather it specifies the number of structure elements including those with free and unlinked branches. This is different from neo-Hookean materials, where the mechanical network is established by a densely crosslinked lattice involving all structure elements. In essence, we suggest ϕ as measure of the density of mechanical structures that may be elevated in heterogenous tumors with complex morphology and structure.

However, we found a large variety of tumor viscoelastic properties: the majority of the prospectively included tumors were softer compared to healthy reference tissue. Two meningeoma showed- as expected by the tumor origin from densely cross-linked dura mater tissue-relatively stiff and highly cross-linked viscoelastic properties. Nevertheless, the malignant transformation in one of the meningeoma induced a comparative softening, and a loss in ϕ (pt. 6). The primary central nervous system lymphoma did not yield significantly altered relative $|G^*|$ -values, although this tumor entity is histologically composed of a densely packed cellularity. On the other hand, this neoplasm at the same time presented us with the lowest ϕ -ratio of all tumors, indicating that lymphatic tumor cells are less cross-linked than, e.g. a meningeoma, and thus may not be directly involved in higher dimensional viscoelastic networks. Thus, viscoelastic tumor properties are influenced by the primary tumor cell origin. The anatomic region, or 'local embedding', of the malignancy might well be of an importance similar to that of tumor consistency. For example, in the presence of cystic tumor regions, or also central tumor necrosis which is often induced by lack of nutrition in fast-growing malignancies, a glioblastoma WHO IV can have an impact on viscoelastic measurements. Furthermore, partial volume effects need to be addressed if they are not to be completely excluded in some cases (e.g. cerebrospinal fluid in the hippocampal malignant glioma, pat. 4).

In our study, fast-growing high-grade primary brain parenchymal tumors (WHO IV) were most likely to yield soft tissue values. Although it is too early to define an individual grading of the malignancy or even to speculate about the individual invasive tumor capacity based on these preliminary viscoelasticity data, it may be postulated that intracranial malignancies show a tendency to soften in comparison to healthy reference tissue, and that the majority of tumors developed a reduction in cross-linking network capability or structure. This notion is supported by biophysical single cell studies, where the cancerous behavior of tumor cells could be attributed to cytoskeletal transformations, inducing cell softening for small deformations and thereby potentially increasing invasive aggressiveness (Fritsch *et al* 2010). In a 3D discrete model it was recently demonstrated that such alterations of individual biomechanical cell properties facilitate and induce the tumor to grow at a much faster rate in comparison to the neighboring healthy cells (Katira *et al* 2012). The set of changing tumor surface molecule expressions and cell–cell, as well as extracellular matrix connections in various stages of tumor growth and metastasis, will be reflected by the individual viscoelastic cell properties and, in the case of a larger tumor, may well be scaled to the order of magnitude quantifiable by MRE.

In summary, brain parenchyma as well as intracranial malignancies can be differentiated based on their biophysical properties. Depending on the cell of origin, the tumor stage and differentiation—and potentially influence by tissue necrosis, cysts, the anatomical region and neighboring tissue—such viscoelastic tissue properties can be assessed non-invasively

in vivo by cerebral MRE. In order to yield sufficient spatial resolution for the biomechanical characterization of intracranial tumors, we modified a recently introduced least-squares solution of the stationary wave equation, facilitating stable solutions of the magnitude $|G^*|$ and the phase angle φ of the complex shear modulus G^* . Our preliminary tumor MRE data revealed a loss in stiffness in all malignancies. Larger studies on selected tumor entities are warranted to establish threshold and reference values for future diagnostic purposes. MRE may thus provide a predictive marker for tumor malignancy and thus contribute to an early, non-invasive clinical assessment of suspicious cerebral lesions.

Acknowledgments

We thank Christine Crozier for carefully editing this manuscript as a native speaker. The work was supported by the German Research Foundation. MS received a research grant and travel support from IMAGE Information Systems Ltd. He is speaker and consultant of IMAGE Information Systems Ltd. London. JW received a Novartis graduate stipend for the evaluation of MRE in multiple sclerosis and serves on the Novartis advisory board.

References

- Anderssen R S and Hegland M 1999 For numerical differentiation, dimensionality can be a blessing! *Math. Comput.* **68** 1121–41
- Bayly P V, Clayton E H and Genin G M 2012 Quantitative imaging methods for the development and validation of brain biomechanics models *Annu. Rev. Biomed. Eng.* 14 369–96
- Bernstein M A, King K F and Zhou X J 2004 Handbook of MRI Pulse Sequences (Burlington: Elsevier/Academic)
- Carcione J 2007 Wave Fields in Real Media: Wave Propagation in Anisotropic, Anelastic, Porous and Electromagnetic Media (Amsterdam: Elsevier)
- Freimann F B, Streitberger K J, Klatt D, Lin K, McLaughlin J, Braun J, Sprung C and Sack I 2012 Alteration of brain viscoelasticity after shunt treatment in normal pressure hydrocephalus *Neuroradiology* **54** 189–96
- Fritsch A, Hockel M, Kiessling T, Nnetu K D, Wetzel F, Zink M and Kas J A 2010 Are biomechanical changes necessary for tumour progression? *Nature Phys.* **6** 730–2
- Green M A, Bilston L E and Sinkus R 2008 In vivo brain viscoelastic properties measured by magnetic resonance elastography *NMR Biomed.* **21** 755–64
- Greenleaf J F, Fatemi M and Insana M 2003 Selected methods for imaging elastic properties of biological tissues *Ann. Rev. Biomed. Eng.* **5** 57–78
- Guo J, Posnansky O, Hirsch S, Scheel M, Taupitz M, Braun J and Sack I 2012 Fractal network dimension and viscoelastic powerlaw behavior: II. An experimental study of structure-mimicking phantoms by magnetic resonance elastography *Phys. Med. Biol.* 57 4041–53
- Hirsch S, Posnansky O, Papazoglou S, Elgeti T, Braun J and Sack I 2013 Measurement of vibration-induced volumetric strain in the human lung *Magn. Reson. Med.* **69** 667–74
- Jurjiu A, Friedrich C and Blumen A 2002 Strange kinetics of polymeric networks modelled by finite fractals *Chem. Phys.* **284** 221–31
- Katira P, Zaman M H and Bonnecaze R T 2012 How changes in cell mechanical properties induce cancerous behavior *Phys. Rev. Lett.* **108** 028103
- Kaye A H and Laws E L 1995 Brain Tumors (London: Churchill Livingston)
- Kruse S A, Rose G H, Glaser K J, Manduca A, Felmlee J P, Jack C R Jr and Ehman R L 2008 Magnetic resonance elastography of the brain *Neuroimage* **39** 231–7
- Landau L D and Lifschitz E M 1986 Theory of Elasticity (Oxford: Pergamon)

New Journal of Physics 15 (2013) 085024 (http://www.njp.org/)

- Manduca A, Oliphant T E, Dresner M A, Mahowald J L, Kruse S A, Amromin E, Felmlee J P, Greenleaf J F and Ehman R L 2001 Magnetic resonance elastography: non-invasive mapping of tissue elasticity *Med. Image Anal.* 5 237–54
- Murphy M C, Huston J 3rd, Jack C R Jr, Glaser K J, Manduca A, Felmlee J P and Ehman R L 2011 Decreased brain stiffness in Alzheimer's disease determined by magnetic resonance elastography *J. Magn. Reson. Imag.* 34 494–8
- Muthupillai R, Lomas D J, Rossman P J, Greenleaf J F, Manduca A and Ehman R L 1995 Magnetic resonance elastography by direct visualization of propagating acoustic strain waves *Science* **269** 1854–7
- Papazoglou S, Xu C, Hamhaber U, Siebert E, Bohner G, Klingebiel R, Braun J and Sack I 2009 Scatter-based magnetic resonance elastography *Phys. Med. Biol.* 54 2229–41
- Papazoglou S, Hirsch S, Braun J and Sack I 2012 Multifrequency inversion in magnetic resonance elastography Phys. Med. Biol. 57 2329–46
- Pattison A J, Lollis S S, Perrinez P R, Perreard I M, McGarry M D, Weaver J B and Paulsen K D 2010 Timeharmonic magnetic resonance elastography of the normal feline brain *J. Biomech.* **43** 2747–52
- Posnansky O, Guo J, Hirsch S, Papazoglou S, Braun J and Sack I 2012 Fractal network dimension and viscoelastic powerlaw behavior: I. A modeling approach based on a coarse-graining procedure combined with shear oscillatory rheometry *Phys. Med. Biol.* 57 4023–40
- Riek K, Millward J M, Hamann I, Mueller S, Pfueller C F, Paul F, Braun J, Infante-Duarte C and Sack I 2012 Magnetic resonance elastography reveals altered brain viscoelasticity in experimental autoimmune encephalomyelitis *Neuroimage Clinical* 1 81–90
- Rump J, Klatt D, Braun J, Warmuth C and Sack I 2007 Fractional encoding of harmonic motions in MR elastography Magn. Reson. Med. 57 388–95
- Sack I, Beierbach B, Hamhaber U, Klatt D and Braun J 2008 Non-invasive measurement of brain viscoelasticity using magnetic resonance elastography *NMR Biomed.* **21** 265–71
- Sack I, Beierbach B, Wuerfel J, Klatt D, Hamhaber U, Papazoglou S, Martus P and Braun J 2009 The impact of aging and gender on brain viscoelasticity *Neuroimage* **46** 652–7
- Sack I, Streitberger K J, Krefting D, Paul F and Braun J 2011 The influence of physiological aging and atrophy on brain viscoelastic properties in humans *Plos One* **6** e23451
- Schiessel H and Blumen A 1995 Mesoscopic pictures of the Sol-Gel transition ladder models and fractal networks Macromolecules 28 4013–9
- Schregel K, Wuerfel E, Garteiser P, Gemeinhardt I, Prozorovski T, Aktas O, Merz H, Petersen D, Wuerfel J and Sinkus R 2012 Demyelination reduces brain parenchymal stiffness quantified in vivo by magnetic resonance elastography *Proc. Natl Acad. Sci. USA* 109 6650–5
- Streitberger K J, Wiener E, Hoffmann J, Freimann F B, Klatt D, Braun J, Lin K, McLaughlin J, Sprung C, Klingebiel R and Sack I 2011 *In vivo* viscoelastic properties of the brain in normal pressure hydrocephalus NMR Biomed. 24 385–92
- Streitberger K J, Sack I, Krefting D, Pfuller C, Braun J, Paul F and Wuerfel J 2012 Brain viscoelasticity alteration in chronic-progressive multiple sclerosis *PloS One* **7** e29888
- Suresh S 2007 Biomechanics and biophysics of cancer cells Acta Biomater. 3 413–38
- Wuerfel J, Paul F, Beierbach B, Hamhaber U, Klatt D, Papazoglou S, Zipp F, Martus P, Braun J and Sack I 2010 MR-elastography reveals degradation of tissue integrity in multiple sclerosis *Neuroimage* 49 2520–5
- Xu L, Lin Y, Han J C, Xi Z N, Shen H and Gao P Y 2007 Magnetic resonance elastography of brain tumors: preliminary results *Acta Radiol.* **48** 327–30